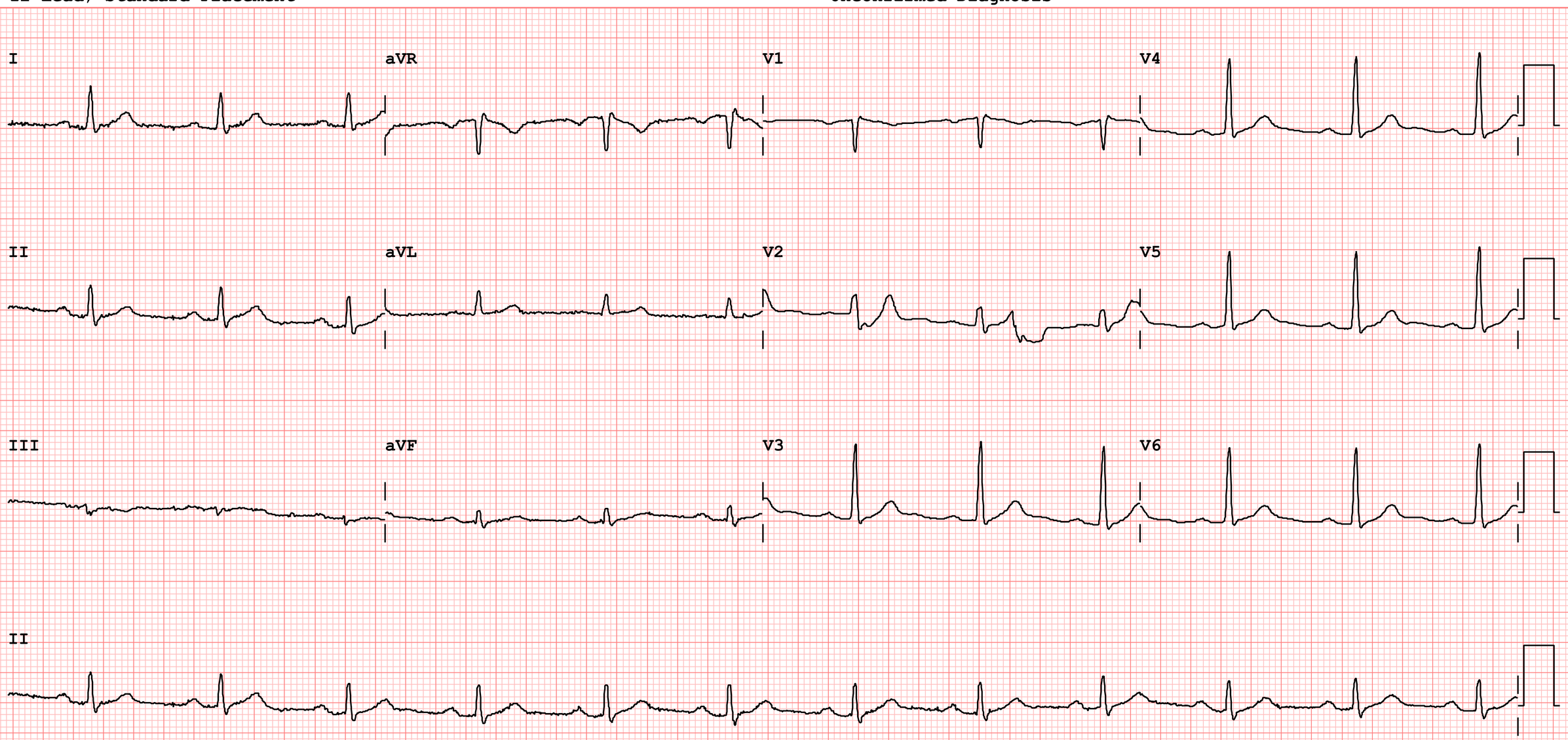
THOTA RAJKUMAR 02/03/2024 13:05:21

51 Years Male SRINIVASA HEART CENTRE,HNK,WGL.

Rate	72	. SINUS RHYTHM	normal P axis, V-rate 50- 99
RR	833	. BORDERLINE PROLONGED PR INTERVAL	PR >202, V-rate 50- 90
PR	206	. ABNORMAL R-WAVE PROGRESSION, EARLY TRANSITION	QRS area>0 in V2
QRSD	73	. BASELINE WANDER IN LEAD(S) V6	
QT	360		
QTcB	394		
QTcF	383		
--AXIS--			
P	16		
QRS	8		
T	34		

- BORDERLINE ECG -

12 Lead; Standard Placement Unconfirmed Diagnosis



Device: Speed: 25 mm/sec Limb: 10 mm/mV Chest: 10.0 mm/mV F 60~ 0.15-150 Hz 100B CL P?